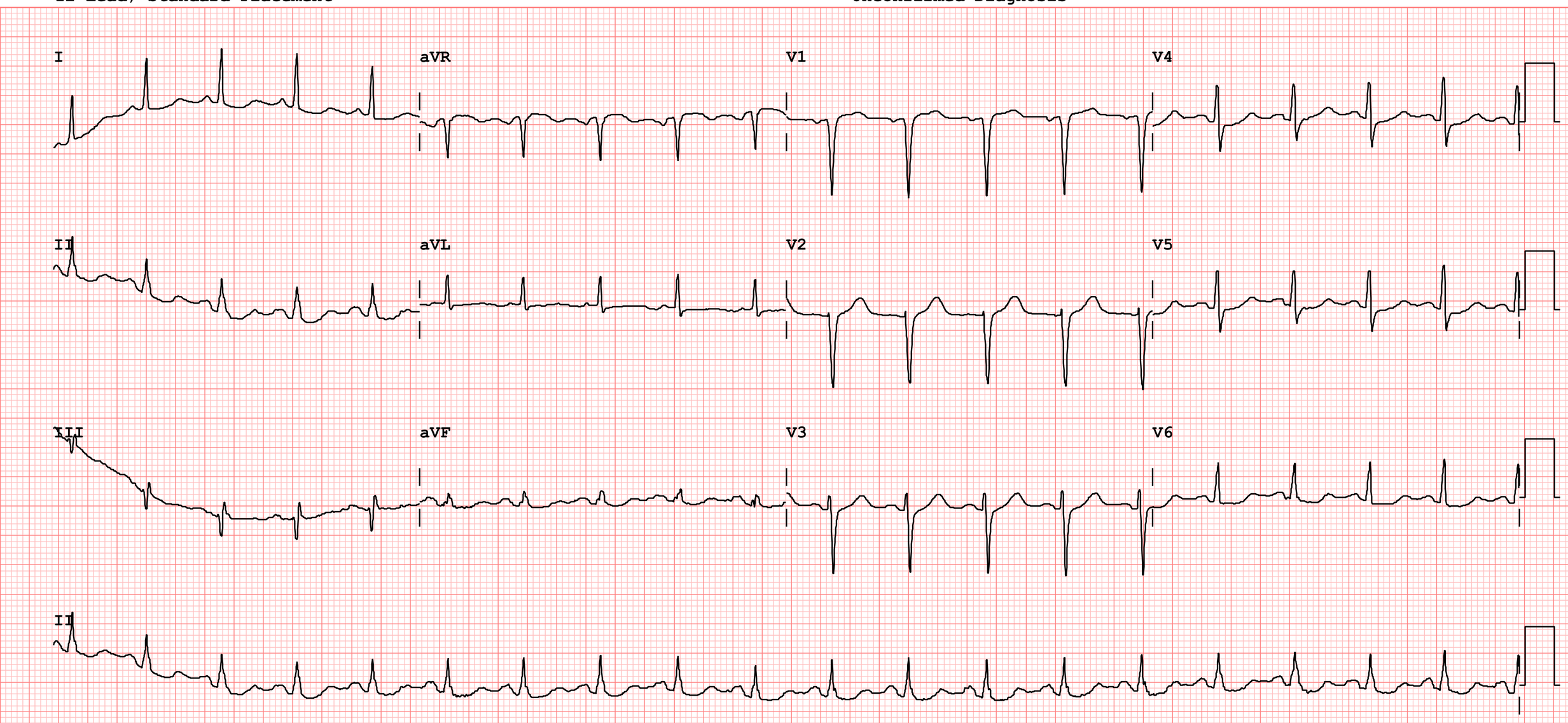
KIRAN KANTEM 28/10/2020 11:55:00

54 Years Male SRINIVASA HEART CENTRE,HNK,WGL.

Rate	116	. SINUS TACHYCARDIA.....rate> 99
RR	517	. LOW VOLTAGE, EXTREMITY AND PRECORDIAL LEADS.....extremity<0.5mV, precordial<1.0mV
PR	139	. ANTEROSEPTAL INFARCT, OLD.....Q >40mS, V1-V2
QRSD	100	. BORDERLINE REPOLARIZATION ABNORMALITY.....ST dep & abnormal T
QT	357	
QTcB	497	
QTcF	445	
--AXIS--		
P	57	
QRS	28	
T		

- ABNORMAL ECG -

12 Lead; Standard Placement Unconfirmed Diagnosis



Device: Speed: 25 mm/sec Limb: 10 mm/mV Chest: 10.0 mm/mV F 60~ 0.15-150 Hz 100B CL P?